Superficial and Deep Muscles of the Head and Neck Anterior View



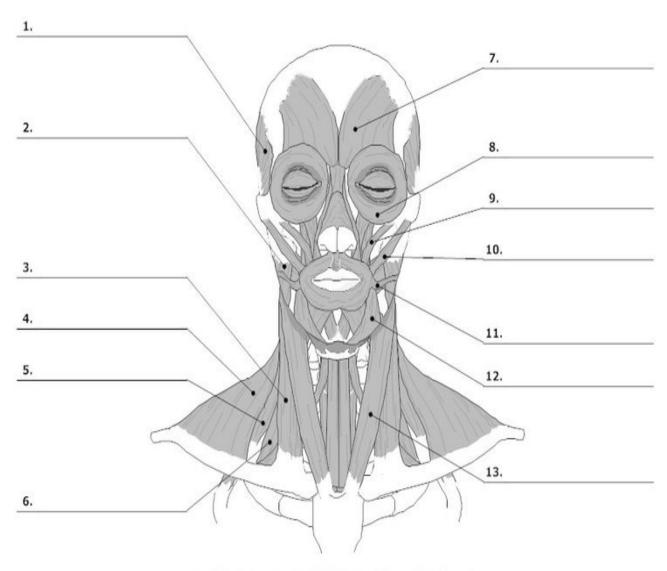

LifeART Collection (mages Copyright @ 1899-2001 by Lippincott Williams & Wilkins, Battimore, MD