The Heart



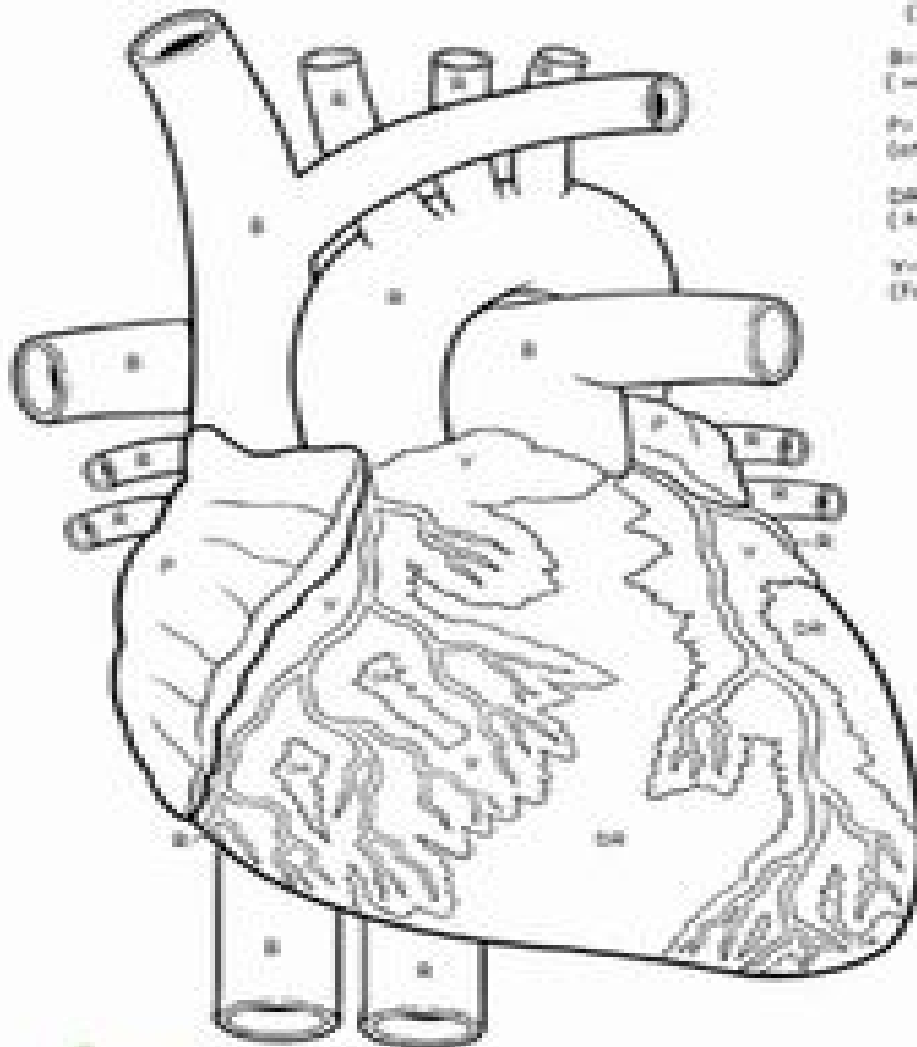

A- bright red
(arteries)

B- blue
(veins)

F- dark purple
(atriums)

D- dark red
(heart muscle)

V- yellow
(fat)