

## Word Bank

Blood Vessels

Choroid

Cornea

Iris

Lens

Muscle

Optic Disc

Pupil

Retina

Sclera



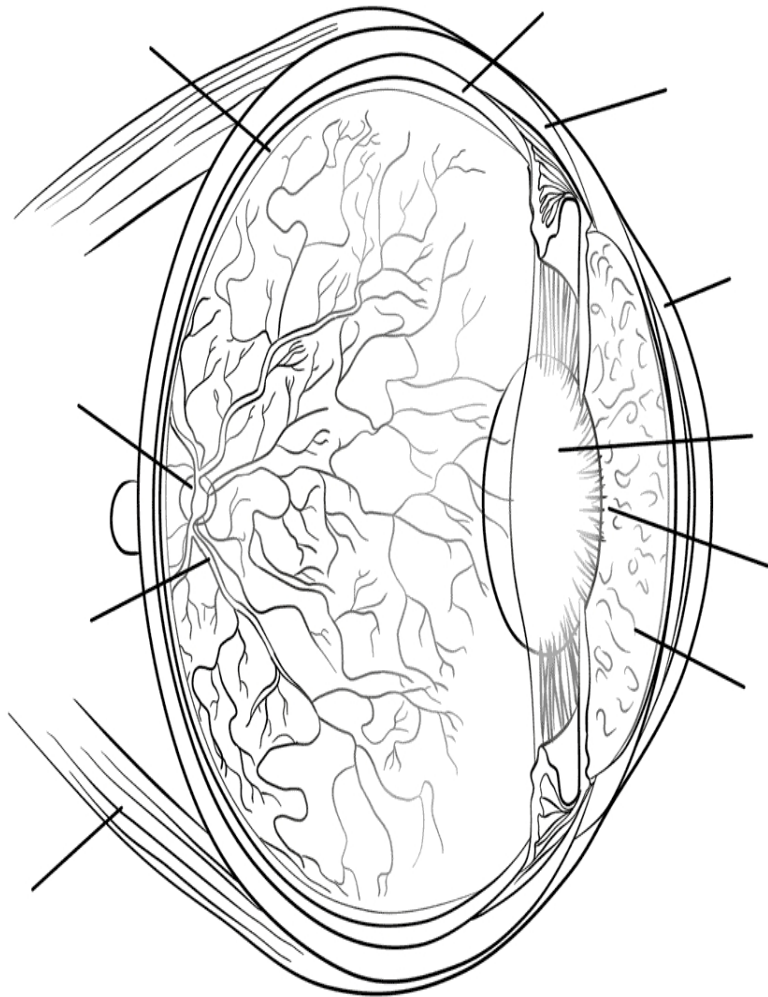

## Anatomy of the Eye