Leg Bones:  
Femur, Tibia and Fibula



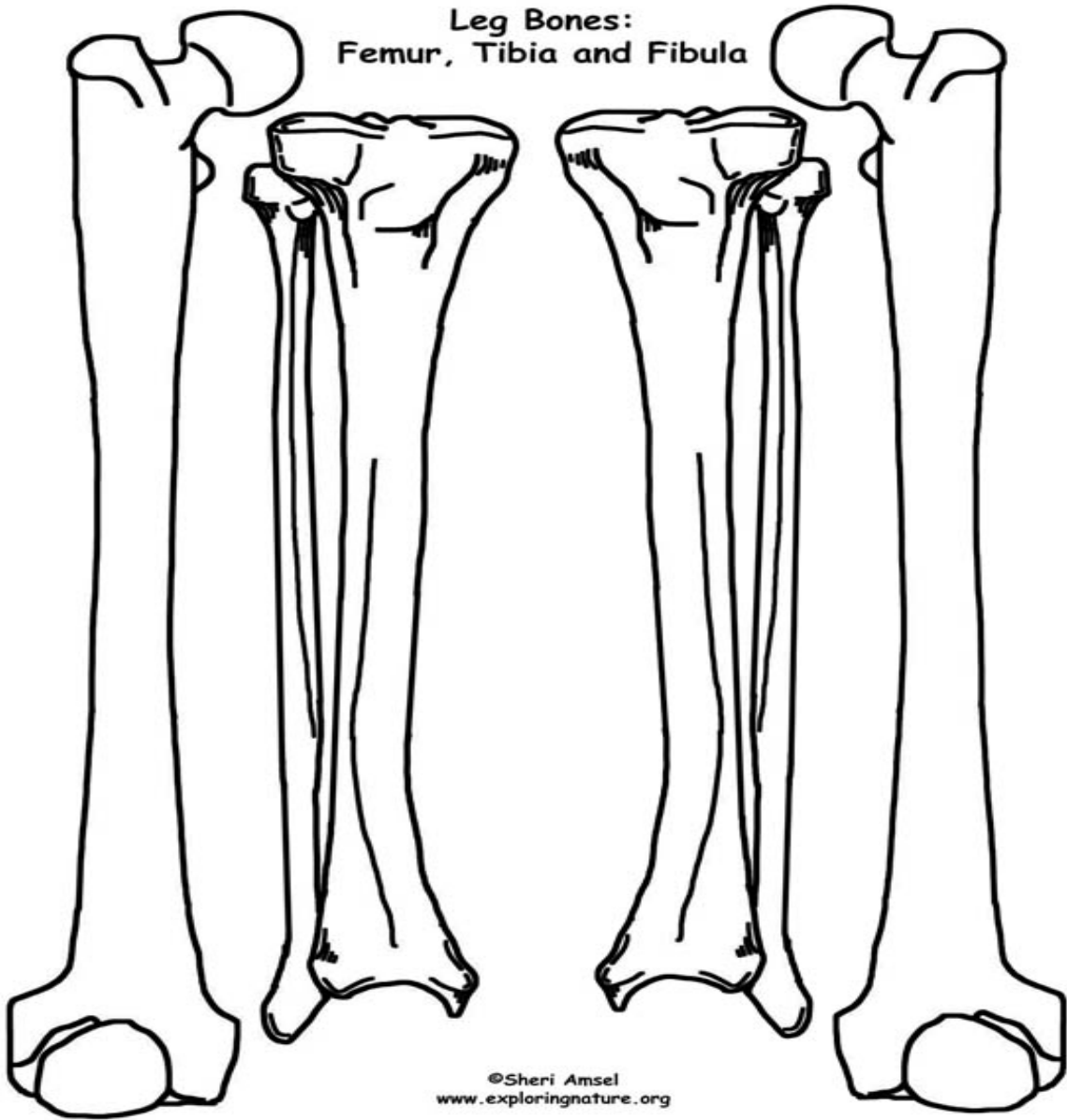

©Sheri Amsel  
[www.exploringnature.org](http://www.exploringnature.org)