Vertebral Column: Vertebra

superior view

lateral view

Cervical Vertebra



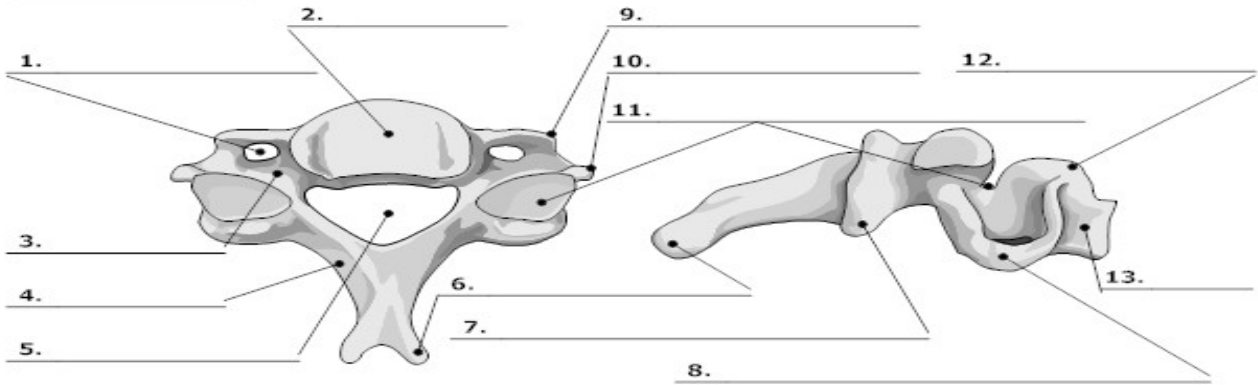

Thoracic Vertebra



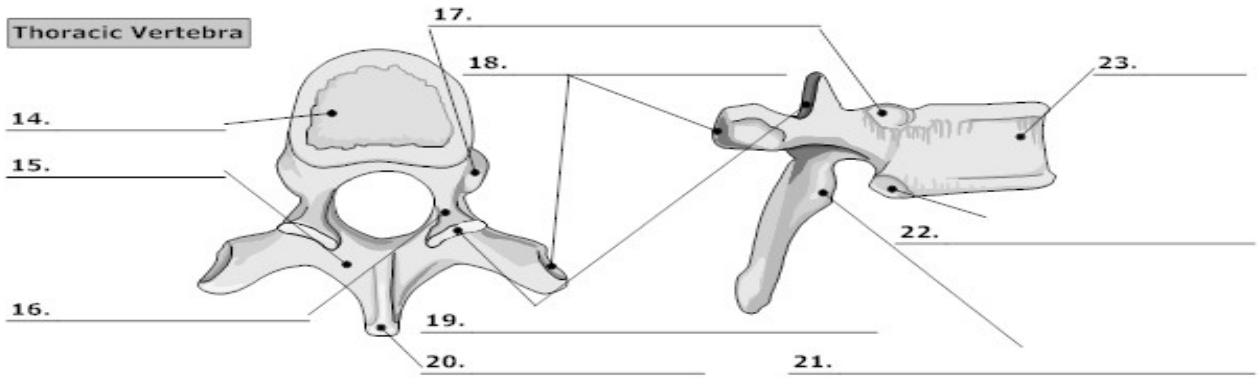

Lumbar Vertebra

