Superficial and Deep Muscles of the Head and Neck Anterior View



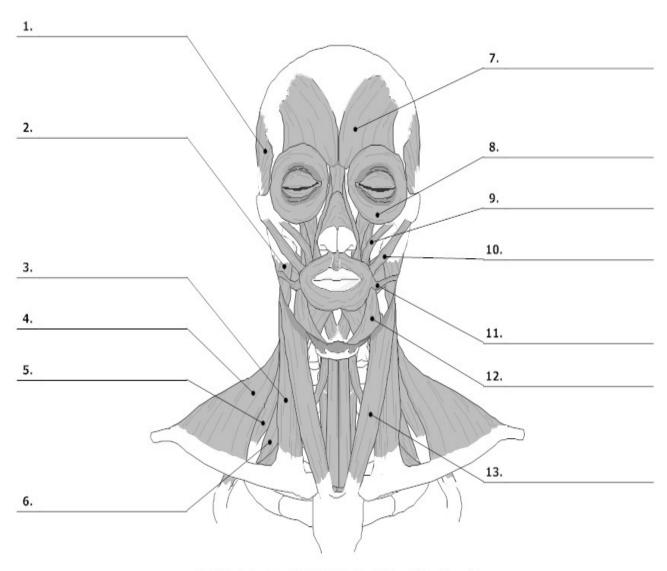

LifeART Collection Images Copyright © 1989-2001 by Lippincott Williams & Wilkins, Baltimore, MD