Bones of the Wrist and Hand Palmar View



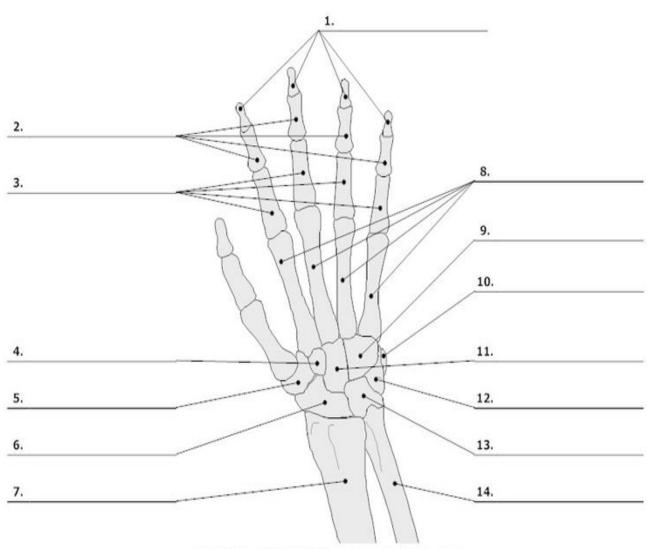

LifeART Collection Images Copyright © 1969-2001 by Lippincott Williams & Wilkins, Baltimore, MD