Human Leg



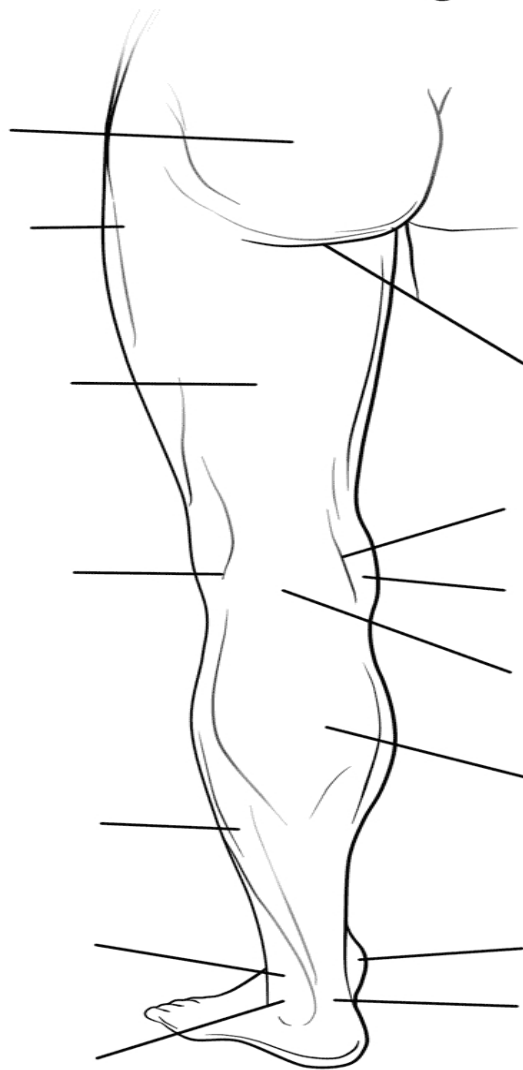

Word Bank

Biceps femoris
Gastrocnemius
Gluteal fold
Gluteus maximus

Hamstrings
Lateral malleolus
Medial malleolus
Tendo calcneus

Popliteal fossa
Semimembranosus
Semitendinosus
Soleus

Tensor fasciae latae
Perona longus and
brevis

Paint the world
SUPER
COLORING