# The Heart



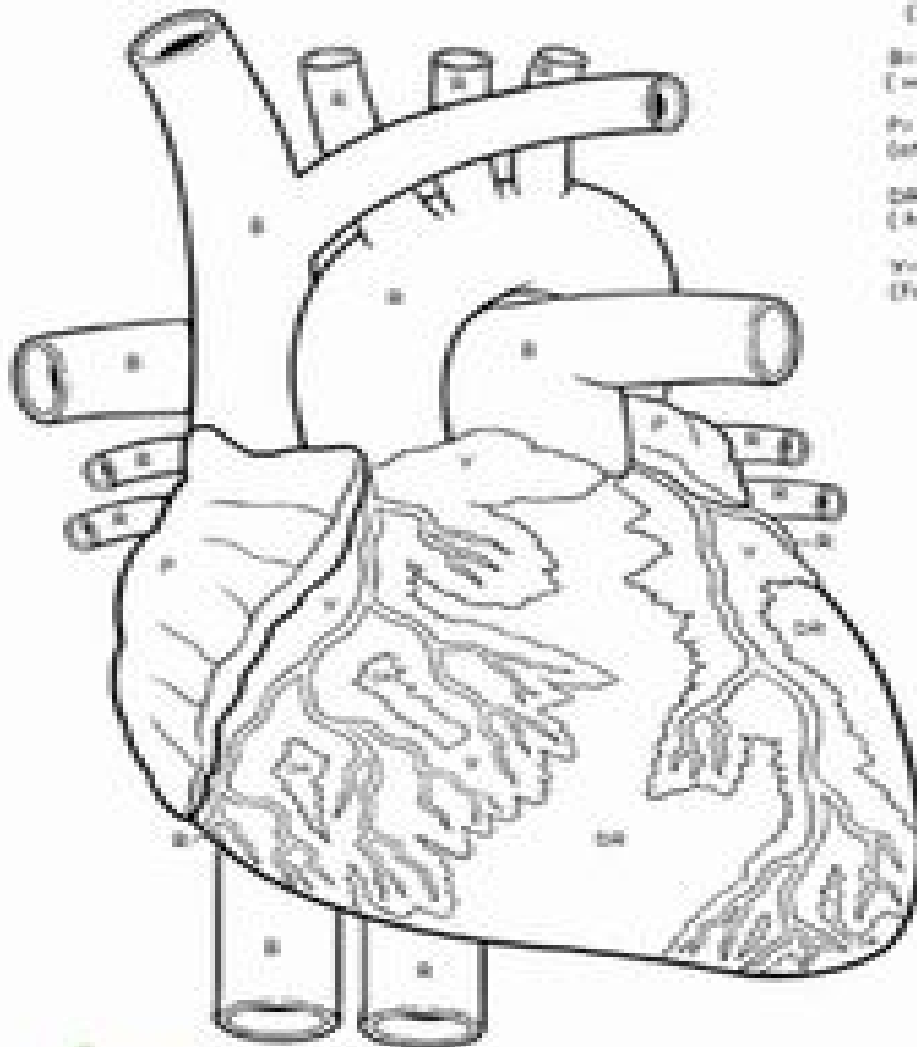

A- bright red  
(arteries)

B- blue  
(veins)

F- dark purple  
(atriums)

D- dark red  
(heart muscle)

V- yellow  
(fat)